MEDTRONIC, INC.
TITLE: SYSTEM AND METHOD FOR PLACING ENDOCARDIAL LEADS
APPLICANT: SUNDQUIST ET AL.
SN: NEW FILING
DOCKET NO.: P9327.00
SHEET 1 0F17



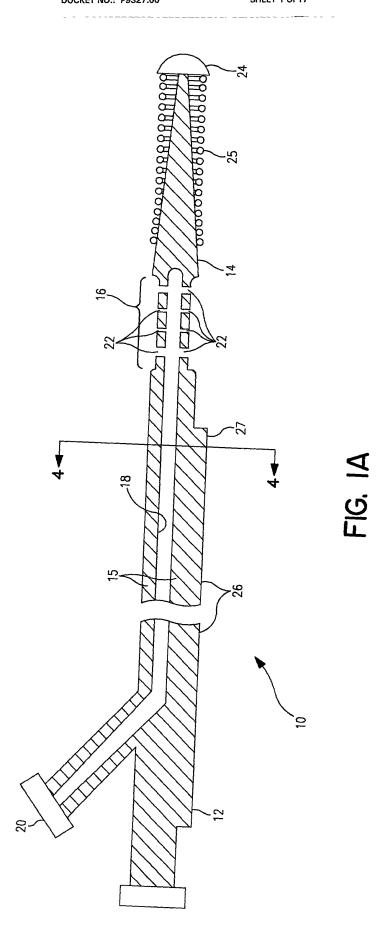

MEDTRONIC, INC.
TITLE: SYSTEM AND METHOD FOR PLACING ENDOCARDIAL LEADS
APPLICANT: SUNDQUIST ET AL.
DOCKET NO.: P9327.00
SHEET 2 0F17

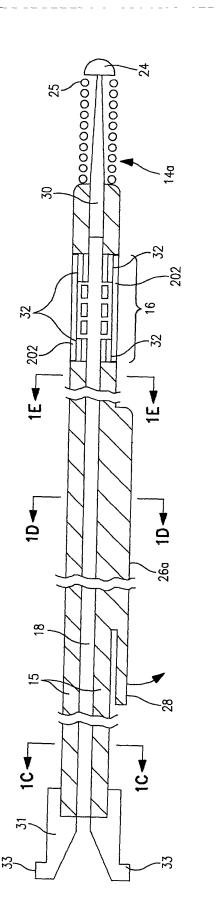

-1G, 1B

MEDTRONIC, INC.
TITLE: SYSTEM AND METHOD FOR PLACING ENDOCARDIAL LEADS
APPLICANT: SUNDQUIST ET AL.
DOCKET NO.: P9327.00

MEDTRONIC, INC.
SN: NEW FILING
SHEET 3 0F17

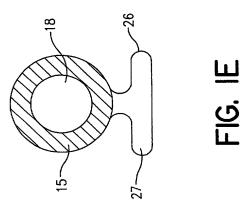

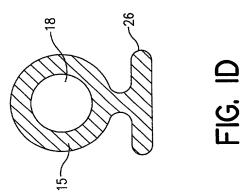

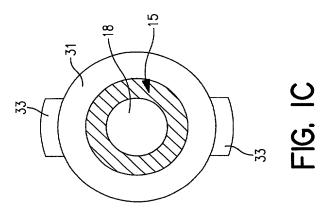

MEDTRONIC, INC.
TITLE: SYSTEM AND METHOD FOR PLACING ENDOCARDIAL LEADS
APPLICANT: SUNDQUIST ET AL.
DOCKET NO.: P9327.00

MEDTRONIC, INC.
SN: NEW FILING
SHEET 4 OF17



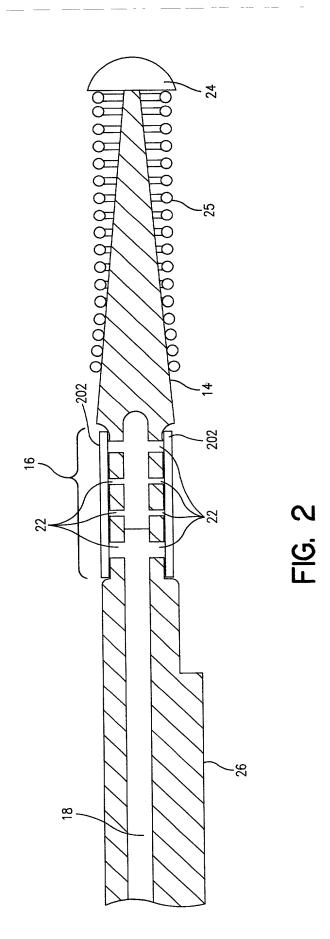

MEDTRONIC, INC.
TITLE: SYSTEM AND METHOD FOR PLACING ENDOCARDIAL LEADS
APPLICANT: SUNDQUIST ET AL.
DOCKET NO.: P9327.00
SHEET 5 OF17

<del>600668</del>888888888888888 302 ∞.



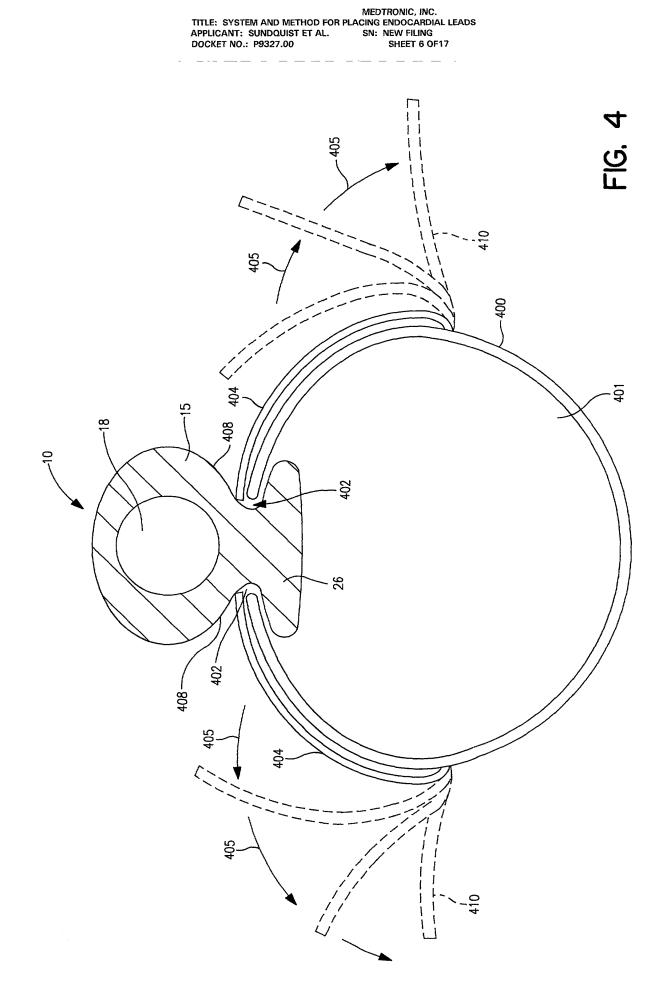

MEDTRONIC, INC.

TITLE: SYSTEM AND METHOD FOR PLACING ENDOCARDIAL LEADS
APPLICANT: SUNDQUIST ET AL.
DOCKET NO.: P9327.00 SHEET 7 0F17



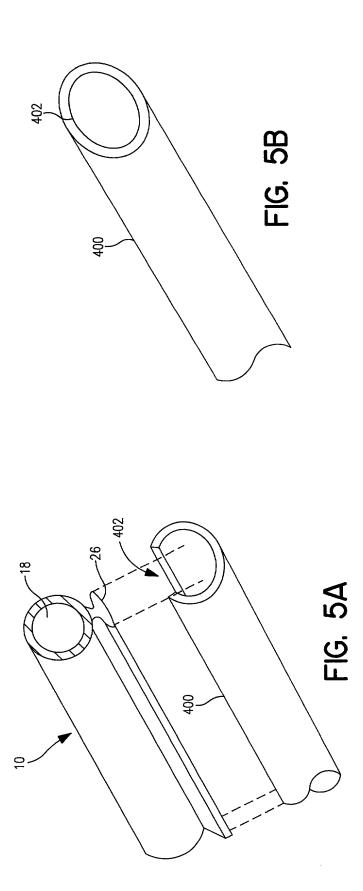

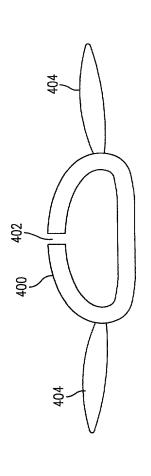

FIG. 5C

## MEDTRONIC, INC. TITLE: SYSTEM AND METHOD FOR PLACING ENDOCARDIAL LEADS APPLICANT: SUNDQUIST ET AL. SN: NEW FILING DOCKET NO.: P9327.00 SHEET 8 0F17

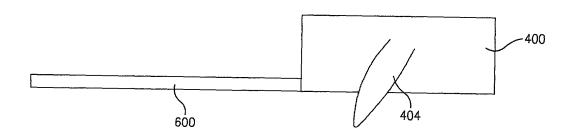

FIG. 6

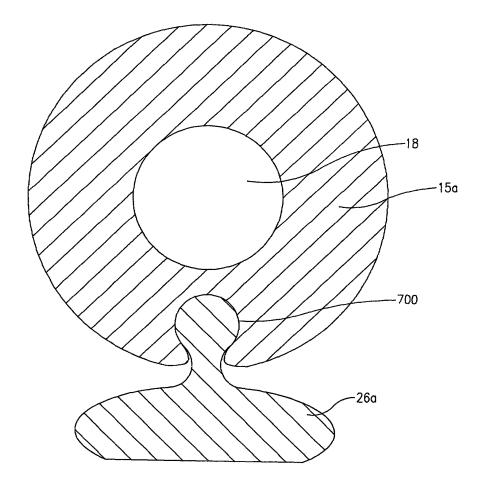

FIG. 7A









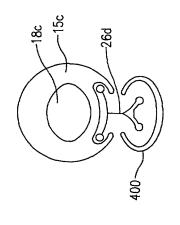

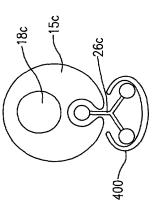

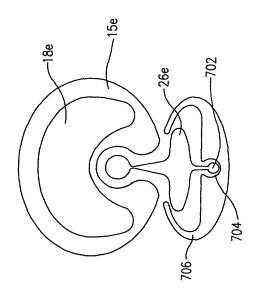

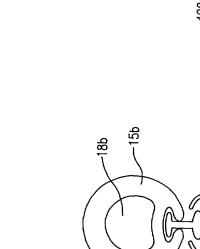

a de la companya del la companya de la companya de

MEDTRONIC, INC.
TITLE: SYSTEM AND METHOD FOR PLACING ENDOCARDIAL LEADS
APPLICANT: SUNDQUIST ET AL.
DOCKET NO.: P9327.00
SHEET 10 OF17

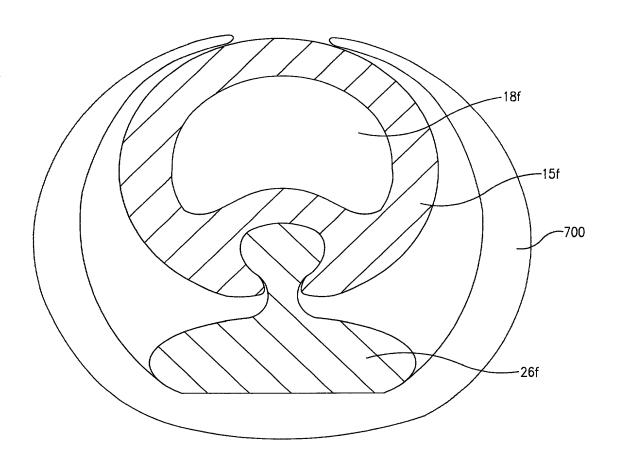

FIG. 7F

MEDTRONIC, INC.
TITLE: SYSTEM AND METHOD FOR PLACING ENDOCARDIAL LEADS
APPLICANT: SUNDQUIST ET AL.
DOCKET NO.: P9327.00

MEDTRONIC, INC.
SN: NEW FILING
SHEET 11 0F17

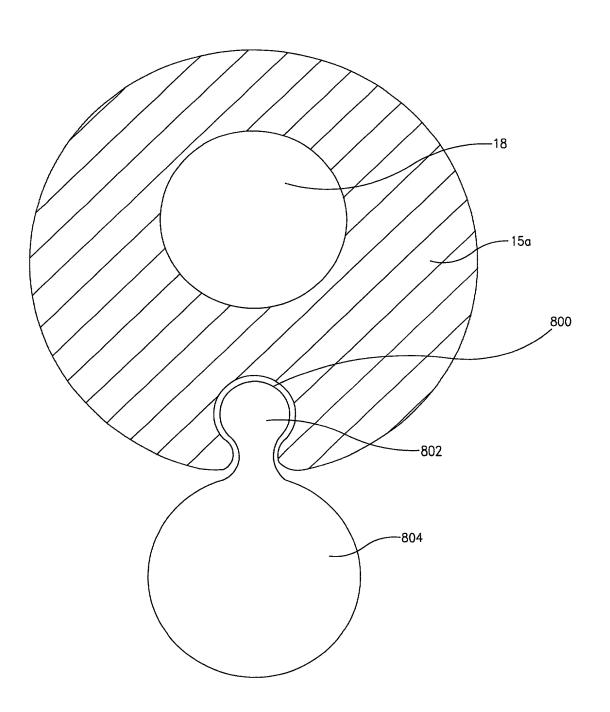

FIG. 8

MEDTRONIC, INC.

TITLE: SYSTEM AND METHOD FOR PLACING ENDOCARDIAL LEADS
APPLICANT: SUNDQUIST ET AL.
DOCKET NO.: P9327.00 SHEET 12 OF17

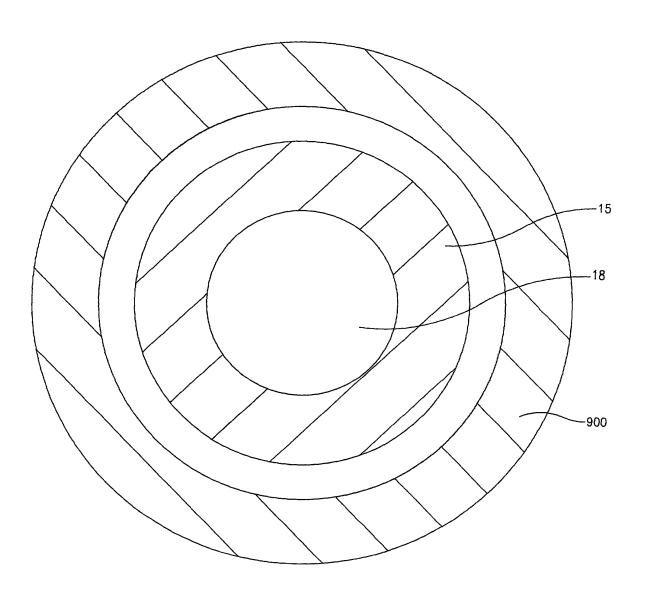

FIG. 9

MEDTRONIC, INC.
TITLE: SYSTEM AND METHOD FOR PLACING ENDOCARDIAL LEADS
APPLICANT: SUNDQUIST ET AL.
DOCKET NO.: P9327.00

MEDTRONIC, INC.
SN: NEW FILING
SHEET 13 0F17



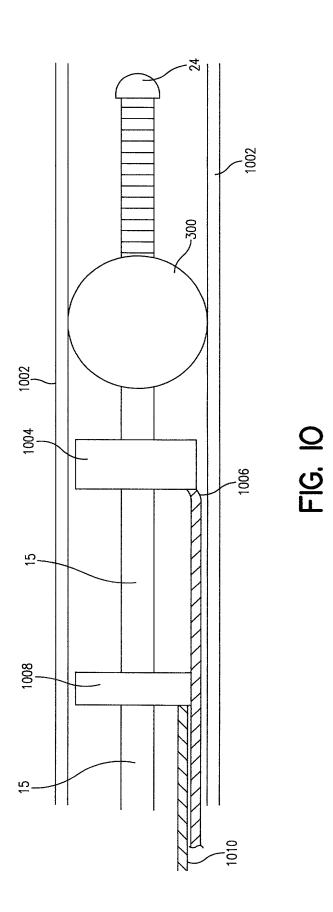

MEDTRONIC, INC.
TITLE: SYSTEM AND METHOD FOR PLACING ENDOCARDIAL LEADS
APPLICANT: SUNDQUIST ET AL.
DOCKET NO.: P9327.00 SHEET 14 OF17



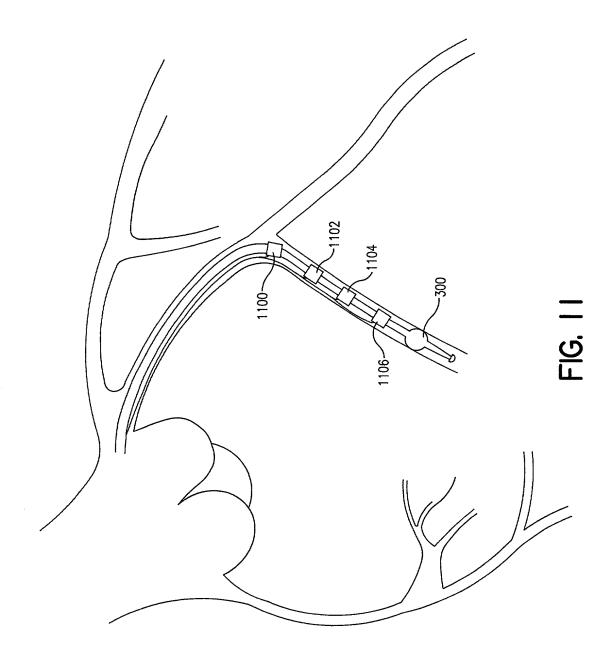

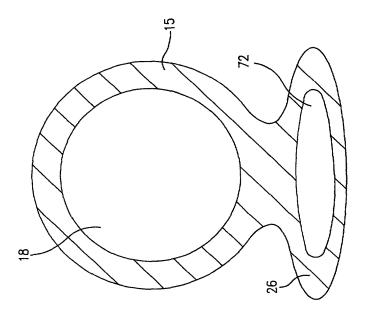

FIG. 12B

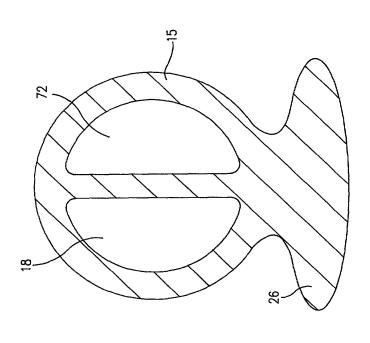

FIG. 12A

MEDTRONIC, INC.
TITLE: SYSTEM AND METHOD FOR PLACING ENDOCARDIAL LEADS
APPLICANT: SUNDQUIST ET AL.
DOCKET NO.: P9327.00 SHEET 16 OF17



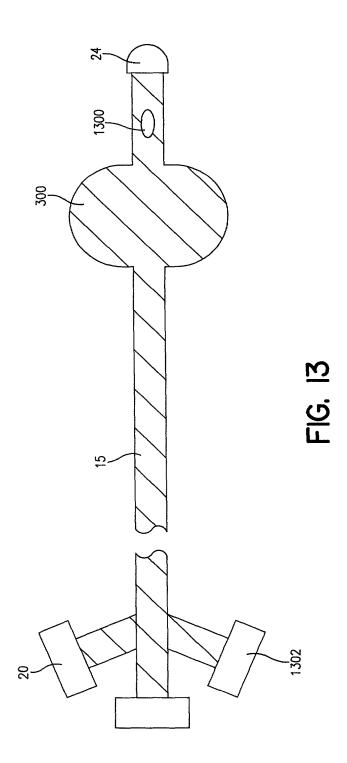

MEDTRONIC, INC.
TITLE: SYSTEM AND METHOD FOR PLACING ENDOCARDIAL LEADS
APPLICANT: SUNDQUIST ET AL.
DOCKET NO.: P9327.00
SHEET 17 0517

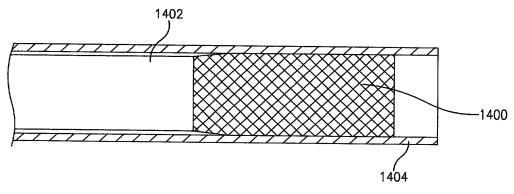

FIG. 14A

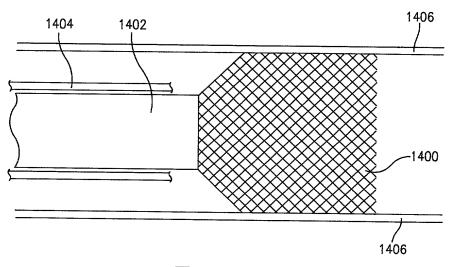

FIG. 14B